

Capnography in the early diagnosis of carbon dioxide embolism during laparoscopy

David Shulman B SC MD CCFP,
H.B. Aronson MB FFARCS(1)

Venous embolism of carbon dioxide occurred during elective diagnostic laparoscopy in a healthy adult female. The diagnosis of gas embolism was made on the basis of the sudden abrupt onset of systolic and diastolic murmurs. The continuously recorded end-tidal carbon dioxide concentration (FETCO₂) increased abruptly from 3.8 to 4.2 per cent and then slowly decreased to 4.0 per cent over the subsequent 30 seconds. CO₂ insufflation was terminated immediately following the establishment of the diagnosis. The patient recovered uneventfully. A transient but rapid rise in FETCO₂ is suggested as a useful early sign of venous CO₂ embolism during laparoscopy.

Key words

COMPLICATIONS; gas embolism, carbon dioxide embolism; MONITORING; end-tidal carbon dioxide.

Laparoscopy for gynaecologic diagnosis and therapy is a well established technique which, in skilled hands, has an acceptably low morbidity. A serious anaesthesia-related complication is embolization of the insufflating gas which was reported in 15 out of 113,253 gynaecologic laparoscopies under general anaesthesia¹ and in one out of 63,845 laparoscopies for liver biopsy.² This low incidence and the relative safety of the procedure^{1,3} may have led to complacency and a reluctance to routinely use invasive monitoring systems, such as the central

venous line, which have been shown to be effective in detecting and treating air embolism during neurosurgery.⁴ However deaths have been reported from embolization of the insufflating gas,⁵⁻⁷ and therefore an examination of non-invasive monitoring is warranted in order to better predict and perhaps to prevent further mishaps. We have been monitoring laparoscopy patients with a precordial stethoscope and capnography and report our findings from an episode thought to be embolism of CO₂.

Case report

A 32-year-old woman, ASA physical status class I, weighing 50 kg, with primary sterility, was admitted for elective diagnostic laparoscopy. Heart sounds were normal preoperatively.

After premedication with meperidine 50 mg and scopolamine 0.3 mg IM, the indirect blood pressure was 105/65 and heart rate 95 beats/min. Anaesthesia was induced with intravenous flunitrazepam 0.4 mg and thiopentone 175 mg, and tracheal intubation carried out following gallamine 10 mg and succinylcholine 90 mg. Ventilation was controlled, with a tidal volume of 600 ml, rate 10 breaths per minute, and with a total gas flow of 7 litres/min (nitrous oxide 5 l/min and oxygen 2 l/min). A Bain circuit was used. Fentanyl 0.15 mg and a succinylcholine 0.1 per cent drip maintained anaesthesia. A precordial stethoscope was placed over the left fourth interspace and a Datex CD300 capnograph was connected via a side arm at the tracheal tube connector. (The capnograph was calibrated from two known CO₂ sources and adjusted for the presence of N₂O by an electrical offset switch.⁸) The initial fractional end tidal CO₂ concentration (FETCO₂) was 3.8 per cent, equivalent to a partial pressure of CO₂ in end tidal gas (PETCO₂) of 3.3 kPa (25 mmHg).

From the Department of Anaesthesia, Hadassah University Hospital, Mount Scopus, Jerusalem, Israel.

Address correspondence to: Dr. D. Shulman, Dept. of Anaesthesia, Hadassah University Hospital, Mount Scopus, P.O. Box 24035, Jerusalem, Israel 91240.

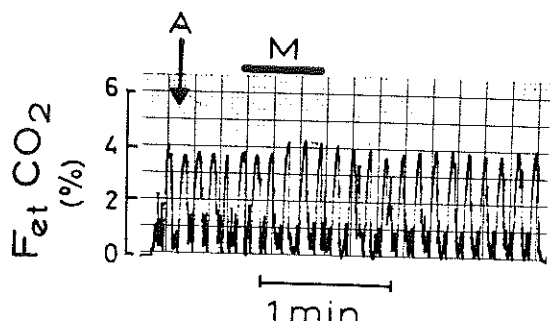

FIGURE 1 Fractional end tidal CO_2 (per cent) vs time. Insufflation of CO_2 started at A. Murmur heard and insufflation discontinued at M.

The patient was placed in the horizontal lithotomy position and a Verres needle introduced into the abdominal cavity at the umbilicus. Carbon dioxide was insufflated at 3 l/min from a Wisap- CO_2 -pneu with 2.7–4.0 kPa pressure recorded. Within approximately 20 sec of the start of the insufflation, a loud coarse systolic murmur with a softer diastolic component was heard over the precordium. The heart rate was 90/min, blood pressure 115/80 with no other change in the patient's condition. The insufflation was immediately stopped and the needle withdrawn. A few seconds later the FETCO_2 increased from 3.8 to 4.2 per cent and then slowly decreased to 4.0 per cent over the next half minute (Figure 1). The patient's legs were taken out of the stirrups in preparation for left lateral decubitus positioning, but at this time the murmur softened and then disappeared. The patient was observed carefully for more than 10 min during which time there were no changes in the vital signs. The capnograph record then showed a gradual increase of the FETCO_2 to 4.5 per cent at which level it remained throughout the procedure. The needle was re-positioned and insufflation repeated uneventfully (Figure 2), and the laparoscopy was then completed with the postoperative diagnosis of extensive intraperitoneal adhesions. The patient awakened immediately after the procedure, at which time the ECG, chest x-ray and blood gases were normal. She subsequently had an uneventful course and was discharged the next day.

Discussion

Embolization of the insufflating gas during induction of pneumoperitoneum for laparoscopy is a sudden

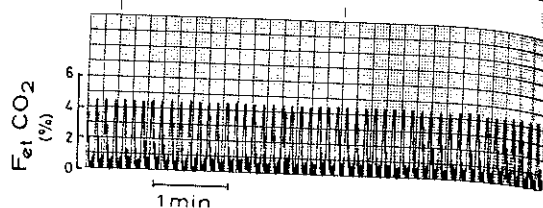

FIGURE 2 Fractional end tidal CO_2 (per cent) vs time. Graph taken during the second insufflation and representative of the record throughout the procedure following the initial abortive insufflation.

dramatic event caused by accidental puncture of intra-abdominal blood vessels with subsequent intravascular insufflation of the gas. The exact site of intravascular insertion of the needle is usually difficult to determine,⁹ though the uterine blood vessels are a likely site of entry of gas following intrauterine insertion of the needle.¹⁰ This approach to the peritoneal cavity thus may predispose to gas embolism and is not recommended. Where intraperitoneal adhesions exist, they fix the otherwise mobile omentum to other structures and may similarly predispose to intravascular penetration and gas embolization.²

When gas is insufflated intravenously it is rapidly carried to the vena cava and right atrium where it forms a "gas lock." This is true both for air^{11,12} and for carbon dioxide,¹³ and can result in obstruction to venous return with a precipitous fall in cardiac output. The churning action of the heart breaks the gas up into small bubbles, producing a foam⁹ which can advance through the right heart and reach the pulmonary circulation, where it may cause pulmonary hypertension and right heart strain.⁹ The amount of gas which will advance in this way is less if the patient is in the left lateral decubitus position,^{13,14} or in the steep head down position¹⁵ as the buoyant foam will then be displaced laterally and inferiorly respectively and out of the main blood channel. The size of the bubbles and the rate of the intravenous entry of the gas will also determine the likelihood of passage of the bubbles through the right heart. During neurosurgery the slow entrainment of small bubbles of air is more likely to result in air entrapment in the pulmonary vessels whereas during laparoscopy the rapid insufflation of gas under high pressure probably causes a "gas lock" in the vena cava and right atrium which would

effectively trap subsequent bubbles and prevent gas entry into the pulmonary vessels.¹¹

Carbon dioxide is used most frequently for laparoscopy because it is more soluble in blood than either air or oxygen, and therefore a greater quantity of embolic carbon dioxide can be tolerated.^{16,17} Absorption of CO₂ is rapid so that dissolution of the foam and reversal of the haemodynamic impairment quickly occur. The platelet aggregation and mediator-induced bronchospasm which occur at air/blood interfaces¹⁸ do not seem to occur with CO₂ emboli. Thus reports of CO₂ embolism have often commented on the rapid reversal of signs and the relatively benign postoperative course^{9,10,15,19}

If however the disturbance is unrecognised and there is continued intravascular insufflation of the CO₂, other gases, chiefly oxygen, begin to diffuse into the bubbles.²⁰ The embolism then will require more time to be absorbed and a vicious cycle could be established. This may account for the reports of permanent injury⁶ and deaths⁵⁻⁷ following CO₂ embolism, and emphasises the importance of prompt diagnosis by the anaesthetist in order to prevent a small embolus from enlarging.

The presenting signs of gas embolism during laparoscopy include sudden profound hypotension, cyanosis, tachycardia and other dysrhythmias, or an alteration in heart tones. The first sign may be pulmonary oedema,²¹ and delayed sudden death has also been reported.⁵

Before making the diagnosis of gas embolism, other causes of sudden cardiovascular collapse during laparoscopy must be eliminated, such as intra-abdominal haemorrhage, pulmonary thromboembolism, pneumothorax or pneumomediastinum, diaphragmatic rupture, excessive intra-abdominal pressure, vasovagal reflex, and hypoventilation which may cause dysrhythmias, especially in the presence of halothane.

Aspiration of gas or foamy blood from a central venous line will establish the diagnosis. Preoperative insertion of a central venous line routinely is not, however, always justified for a low risk procedure.

Diagnosis of gas embolism by non-invasive means and at an earlier stage would clearly be more beneficial, and monitoring of the heart sounds with a precordial or oesophageal stethoscope may accomplish this. Heart sound changes reliably detect air embolism⁴ and may also help to establish the rate and

quantity of air infused.¹¹ Typical murmurs of air embolism may occur in the absence of clinical signs^{4,22} and at times, even before changes in the heart sounds are heard on the Doppler apparatus.^{4,23} During CO₂ insufflation for laparoscopy, the sudden onset of "mill wheel" murmurs in two cases,^{9,19} and of a coarse sloshy murmur in another case¹⁵ was followed by cardiovascular collapse and was attributed to CO₂ embolism. In our patient the sudden appearance of a murmur which had the characteristics of a "mill wheel" murmur, was highly suggestive of this diagnosis and immediate cessation of the insufflation probably prevented deterioration of the clinical status.

The most sensitive monitor of intra-cardiac gas is the oesophageal Doppler apparatus which can detect as little as 0.05 ml of air.²⁴ The precordial Doppler is sensitive to 2 ml of CO₂ injected into the right atrium,²³ and has been used during laparoscopy in 100 patients, with no evidence of intra-cardiac gas.²⁵ This would seem to confirm that gas embolism during laparoscopy does not commonly occur sub-clinically as is the case during neurosurgery.

Other factors which should alert the observant anaesthetist are the presence of blood on aspiration from the Verres needle, pulsations of the flow meter with the patient's pulse during insufflation,¹⁵ and absence of signs of distention of the abdomen in spite of an adequate volume of insufflated gas.

Capnography is a useful non-invasive monitoring technique in anaesthesia which reflects reasonably accurately the arterial CO₂ tension in patients without serious cardiopulmonary disease.^{26,27} The FETCO₂ immediately reflects changes in ventilation and circulatory status as well as alterations in position and temperature of the patient. It is very sensitive to changes in lung mechanics which may occur during anaesthesia, especially changes in alveolar dead space.^{27,28}

The patient described in this report showed a transient 0.4 per cent increase in FETCO₂ which began a few seconds after the onset of the murmur. No comparable abrupt rise was noted in any one of 57 patients undergoing gynecologic laparoscopies monitored by capnography by one of us (DS). In these cases there was generally a very gradual rise of FETCO₂ over the course of the laparoscopies (mean duration 32 min) which reached its maximum at the end of the procedure. The mean rise at this time was 0.2 per cent (± 0.4 per cent) which is

small compared to the mean rise found by Seed *et al.*,²⁶ probably because we tried to adjust the ventilation to maintain a constant FETCO₂, in spite of the steep head down position of the patient. There were no changes in the heart sounds in any of these patients, all of whom were monitored with an oesophageal or pre-cordial stethoscope.

We know of no previous clinical case report of CO₂ embolus where capnographic monitoring was coincidentally used. Oppenheimer *et al.* demonstrated in dogs that CO₂ embolization caused a biphasic change in PETCO₂.²⁹ The initial increase in PETCO₂ was probably the result of excretion of CO₂, which had been absorbed into the blood, by the lungs. The subsequent decrease was explained by blockage of the pulmonary arterioles by bubbles of CO₂ resulting in increased alveolar dead space. This effect is similar to but less marked than that due to air emboli since CO₂ emboli do not produce bronchoconstriction or changes in pulmonary compliance as do air bubbles¹⁸ and also disappear more rapidly from the pulmonary circulation.¹⁸ Thus a small CO₂ embolus may produce only the initial rise in FETCO₂ without a significant subsequent decrease.

In our patient there were no obvious causes for the simultaneous appearance of a heart murmur and a transient rise in FETCO₂ other than CO₂ embolus. The patient was in the horizontal position and there were no changes in the ventilator settings at that time. Absorption of CO₂ from the peritoneum should not have been significant at the beginning of the procedure,²⁶ nor were there subsequent disturbances in the otherwise smooth record of FETCO₂ (Figure 2). Though not in itself sufficient to establish the diagnosis, the pattern seen on the capnograph record, coinciding with a transient heart murmur, is suggestive of CO₂ embolus. Changes in FETCO₂ may in this way complement other signs of CO₂ embolism and help to confirm this diagnosis.

Treatment of gas embolus consists initially of immediate cessation of the insufflation and placing the patient in the left lateral decubitus (Durant's) position.¹⁴ The steep head down position has also been advocated¹⁵ but since the gas bubble may be found at the junction of the inferior vena cava and the atrium,¹³ assumption of this position may cause the bubble to enter further into the cardiac chambers and this may increase the disturbance to blood flow. Discontinuing nitrous oxide will allow 100 per cent

oxygen to be given, but will not result in reduction of the size of a CO₂ embolus, as is the case with air embolus. This is due to the similarity of the solubilities in blood of N₂O and CO₂¹⁵ so that there will not be significant diffusion of N₂O into or out of the CO₂ bubbles. Hyperventilation will, however, increase CO₂ excretion. If these simple measures are not rapidly effective, a central venous catheter may be introduced for aspiration of the gas, though Alvaran *et al.*³⁰ have shown in dogs that during air embolus aspiration of air in this way was no more effective than the left lateral decubitus position. Cardio-pulmonary resuscitation may be necessary in order to maintain oxygenation of vital organs.

In summary, we have described the sudden appearance during laparoscopy of a heart murmur that coincided with a transient rise in FETCO₂ during insufflation of CO₂ and we have attributed these findings to CO₂ embolism. Early diagnosis and immediate cessation of the insufflation probably prevented progression of the haemodynamic disturbance. We recommend continuous monitoring of the heart sounds routinely during this procedure and, if available, capnographic monitoring which may provide information that will assist the anaesthetist in making the diagnosis of gas embolism early.

References

- 1 Phillips J, Keith D, Hulka J, Keith L. Gynecologic laparoscopy in 1975. *J Reprod Med* 1976; 16: 205-17.
- 2 Bruhl W. Complications of laparoscopy and liver biopsy under vision: the results of a survey. *German Med Monthly* 1967; 12: 31-2.
- 3 Peterson HB, DeStefano F, Greenspan JR, Ory HW. Mortality associated with tubal sterilization in United States hospitals. *Am J Obstet Gynecol* 1982; 143: 125-9.
- 4 Michenfelder JD, Martin JT, Altenburg BM, Rehder K. Air embolism during neurosurgery. *JAMA* 1969; 208: 1353-8.
- 5 Root B, Levy MN, Pollack S, Lubert M, Pathak K. Gas embolism death after laparoscopy delayed by trapping in the portal circulation. *Anesth Analg* 1978; 57: 232-7.
- 6 Ivankovich AD, Albrecht RF, Zahed B, Bonnet RF. Cardiovascular collapse during gynecological laparoscopy. *Ill Med J* 1974; 145: 58-61.
- 7 McKenzie R. Laparoscopy. *NZ Med J* 1971; 74: 87-91.

It not result in reduction
s, as is the case with air
the similarity of the
and CO₂¹⁵ so that there
ion c O into or out of
tilation will, however,
these simple measures
central venous catheter
tion of the gas, though
in dogs that during air
this way was no more
al decubitus position.
ion may be necessary
tion of vital organs.
described the sudden
y of a heart murmur
ent rise in FETCO₂
d we have attributed
1. Early diagnosis and
fflation probably pre-
dynamic disturbance.
onitoring of the heart
procedure and, if
itoring which may
ssist the anaesthetist
embolism early.

ieith L. Gynecologic
Med 1976; 16:

roscopy and liver
of a survey. German

nsman JR, Ory HW.
rilization in United
necol 1982; 143:

mburg BM, Rehder
gery. JAMA 1969;

M, Pathak K. Gas
delayed by trap-
sth Analg 1978;

ed B, Bonnet
g gynecologi-
45: 58-61.

ed J 1971; 74:

- 8 Blackburn JP, Williams TR. Evaluation of the Datex CD-101 and Godard capnograph mark II infra-red carbon dioxide analysers. *Br J Anaesth* 1980; 52: 551-5.
- 9 Yacoub OF, Cardona I, Coveler LA, Dodson MG. Carbon dioxide embolism during laparoscopy. *Anesthesiology* 1982; 57: 533-5.
- 10 Morison DH, Riggs, JRA. Cardiovascular collapse in laparoscopy. *Can Med Assoc J* 1974; 111: 433-7.
- 11 Adornato DC, Gildenberg PL, Ferrario CM, Smart J, Frost EAM. Pathophysiology of intravenous air embolism in dogs. *Anesthesiology* 1978; 49: 120-7.
- 12 Benedetto AR, Hoff BH, Nusynowitz ML, Smith RB, Wilson A. Direct scintigraphic visualization of right ventricular airlock in fatal venous air embolism in dogs (Abstract). *Anesth Analg* 1983; 62: 250.
- 13 Hipona FA, Ferres EJ, Pick R. Capnocavography, a new technique for examination of the inferior vena cava. *Radiology* 1969; 92: 606-9.
- 14 Durant TM, Oppenheimer MJ, Lynch PR, Ascanio G, Webber D. Body position in relation to venous air embolism: a roentgenological study. *Am J Med Sci* 1954; 227: 509-20.
- 15 Nichols SL, Tompkins BM, Henderson PA. Probable carbon dioxide embolism during laparoscopy; case report. *Wis Med J* 1981; 80: 27-9.
- 16 Kunkler A, King H. Comparison of air, oxygen, and carbon dioxide embolization. *Ann Surg* 1959; 149: 95-9.
- 17 Graff TD, Arbogast NR, Phillips OC, Harris LC, Brazier TM, Baltimore SM. Gas embolism: a comparative study of air and carbon dioxide as embolic agents in the systemic venous system. *Am J Obstet Gynecol* 1959; 78: 259-65.
- 18 Khan MA, Alkalay I, Suetsugu S, Stein M. Acute changes in lung mechanics following pulmonary emboli of various gases in dogs. *J Appl Physiol* 1972; 33: 774-7.
- 19 Clark CC, Weeks DB, Gudson JP. Venous carbon dioxide embolism during laparoscopy. *Anesth Analg* 1977; 56: 650-2.
- 20 Stauffer HM, Durant TM, Oppenheimer MJ. Gas embolism. *Radiology* 1956; 66: 686-92.
- 21 Desai S, Roaf E, Liu P. Acute pulmonary edema during laparoscopy. *Anesth Analg* 1982; 61: 699-700.
- 22 Ngai SH, Stinchfield FE, Trinder L. Air embolism during total hip arthroplasties. *Anesthesiology* 1974; 40: 405-7.
- 23 Michenfelder JD, Miller RH, Gronert GA. Evaluation of an ultrasonic device (Doppler) for the diagnosis of venous air embolism. *Anesthesiology* 1972; 36: 164-7.
- 24 Martin RJ, Colley PS. Evaluation of transoesophageal Doppler detection of air embolism in dogs. *Anesthesiology* 1983; 58: 117-23.
- 25 Wadhwa RK, McKenzie R, Wadhwa SR, Katz DL, Byers JF. Gas embolism during laparoscopy. *Anesthesiology* 1978; 48: 74-6.
- 26 Seed RF, Shakespeare TF, Muldoon MJ. Carbon dioxide homeostasis during anesthesia for laparoscopy. *Anaesthesia* 1970; 25: 223-31.
- 27 Smalhout B, Kalenda Z. An atlas of capnography, vol 1. The Netherlands: Kerckebosch-Zeist 1975.
- 28 Nunn JF. Applied respiratory physiology, second edition. London: Butterworths 1977.
- 29 Oppenheimer MJ, Durant TM, Stauffer HM, Steward GH, Lynch PR, Barrera F. In vivo visualization of intracardiac structures with gaseous carbon dioxide. *Am J Physiol* 1956; 186: 325-34.
- 30 Alvaran SB, Toung JK, Graff TE, Benson DW. Venous air embolism: comparative merits of external cardiac massage, intracardiac aspiration, and left lateral decubitus position. *Anesth Analg* 1978; 57: 66-70.

Résumé

Une embolie de gaz carbonique a été détectée pendant une laparoscopie diagnostique chez une femme en bonne santé. Le diagnostic a été posé grâce à l'apparition subite de souffles cardiaques systolique et diastolique caractéristiques. L'enregistrement continu de la pression partielle de CO₂ télé-expiratoire (FETCO₂) a montré une élévation abrupte de 3.8 à 4.2 pour cent puis une descente lente à 4.0 pour cent en 30 secondes. L'insufflation de CO₂ fut arrêtée dès le diagnostic posé. La patiente a récupéré sans problème. Une élévation rapide et transitoire de FETCO₂ semble être un signe précoce utile de l'embolie de CO₂ pendant une laparoscopie.